

Pulmonary atresia with intact ventricular septum





Normal Heart:



Pulmonary atresia with intact ventricular septum:



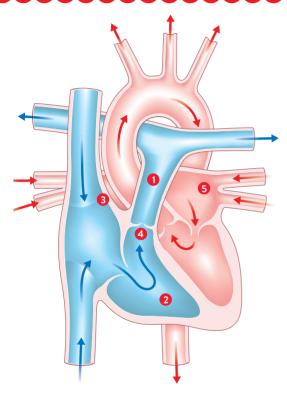

- Pulmonary artery
 Right ventricle
 Atrial septum
- 4 Pulmonary valve5 Left atrium

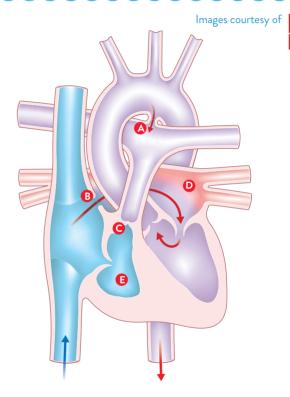

- ⚠ The duct
- Atrial septal defect
 Blocked pulmonary valve
 Small right ventricle
- Oxygen-rich and oxygen-poor blood mix in left atrium





If you have any questions or are concerned please contact the Cardiac Nurse Specialists at Bristol Royal Hospital for Children on:

0117 342 8286 or **0117 342 8578** 08:00-16:00 Monday to Friday

Or contact Dolphin Ward on: 0117 342 8332

Useful Website: www.swswchd.co.uk





If you would like to give a donation or fundraise to support Dolphin Ward please contact The Grand Appeal, the Bristol Children's Hospital Charity on 0117 927 3888 or email hello@grandappeal.org.uk

www.grandappeal.org.uk





